

where ever
you go....
take a smile
with you



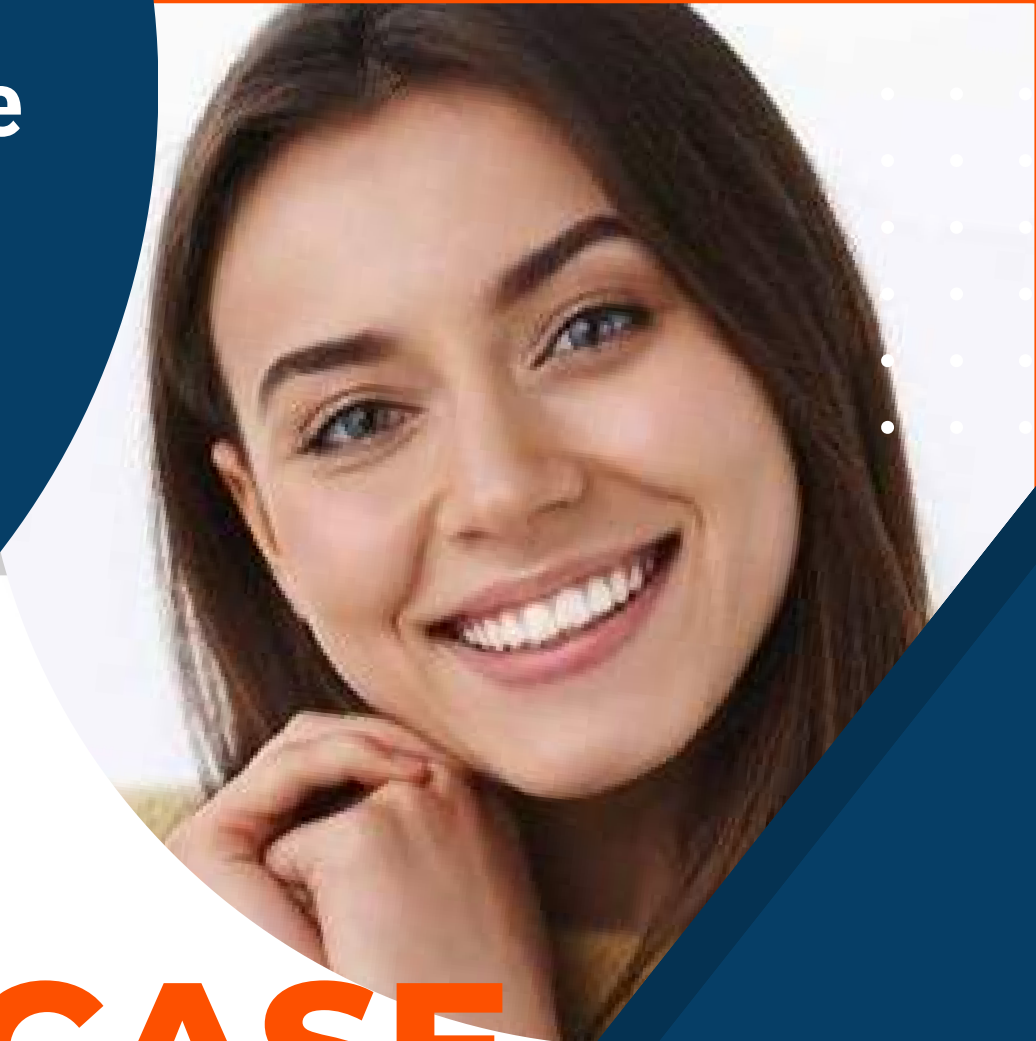

CASE COMPENDIUM

Contact with us: 9849492909
support@mydentaligners.com

Chief Complaint: Anterior spacing and proclination.

Diagnosis: Angles class 1 malocclusion with anterior Spacing.

PRETREATMENT ORAL IMAGES



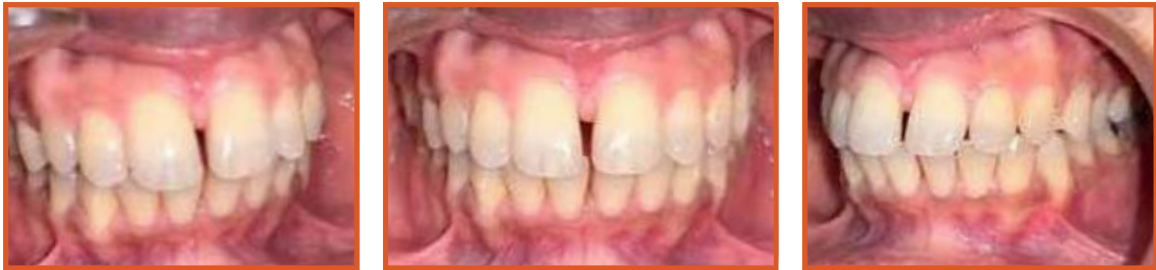

POST TREATMENT ORAL IMAGES



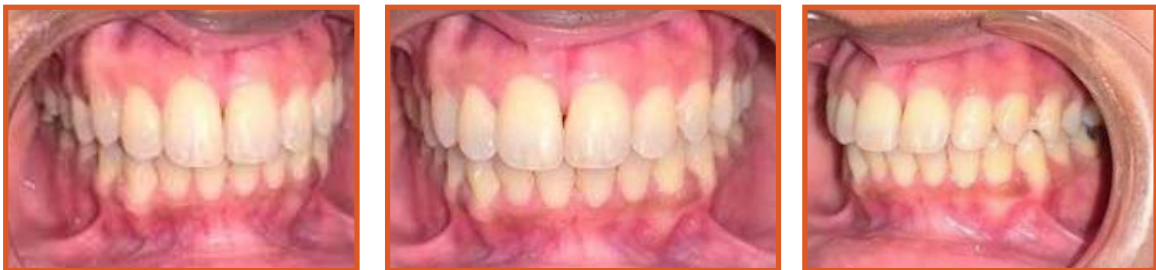

Treatment Plan: Spaces closed and proclination corrected.

Case Type: (14 sets)

Attachments: Retentive attachments: 16, 12, 22, 26, 36, 34, 44, 46.

Mesiodistal Attachment – 11, 21.

Duration of Treatment: 7 months.

Critical Appraisal: Results achieved in time Bite settling required.

Retention Protocol: Frenectomy and Upper and lower fixed retention and Removable essix retainer at night time wear for 1 year.

Chief Complaint: Anterior spacing and proclination.

Diagnosis: Angles class 1 malocclusion with anterior Spacing

PRETREATMENT ORAL IMAGES



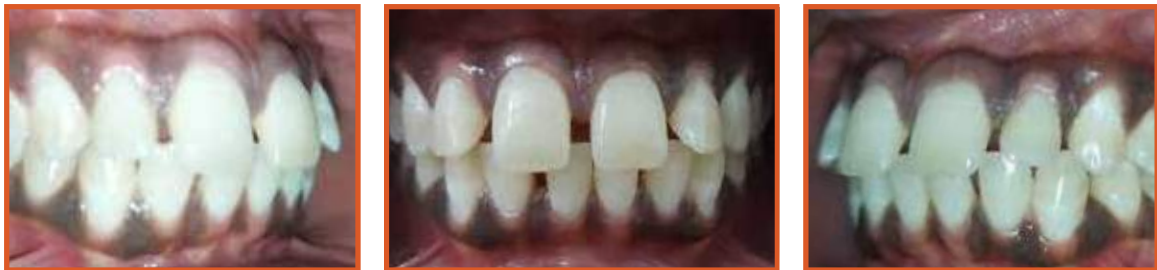

POST TREATMENT ORAL IMAGES



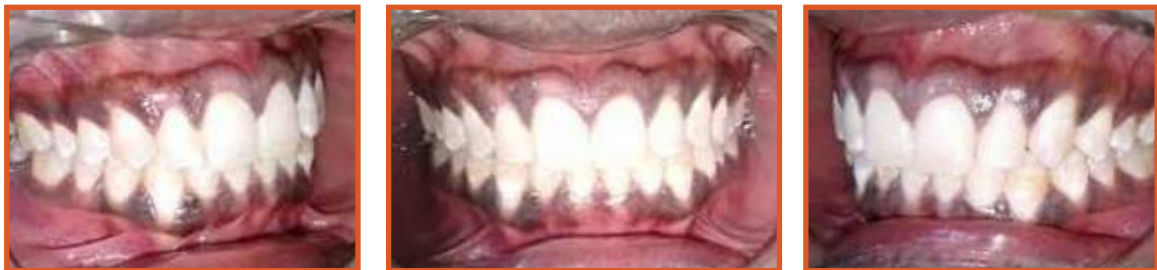

Treatment Plan: Spaces closed and proclination corrected.

Case Type: (15 sets)

Attachments: Retentive attachments: 16, 26, 36, 34, 44, 46

Mesiodistal attachment – 11, 21, 32, 31, 41, 42.

Duration of Treatment: 7.5 months.

Critical Appraisal: Results achieved in time Bite settling required.

Retention Protocol: Frenectomy and Upper and lower fixed retention & Removable essix retainer at night time wear for 1 year.

Chief Complaint: Upper anterior proclination correction.

Diagnosis: Angles class 1 malocclusion with anterior Proclination.

PRETREATMENT ORAL IMAGES



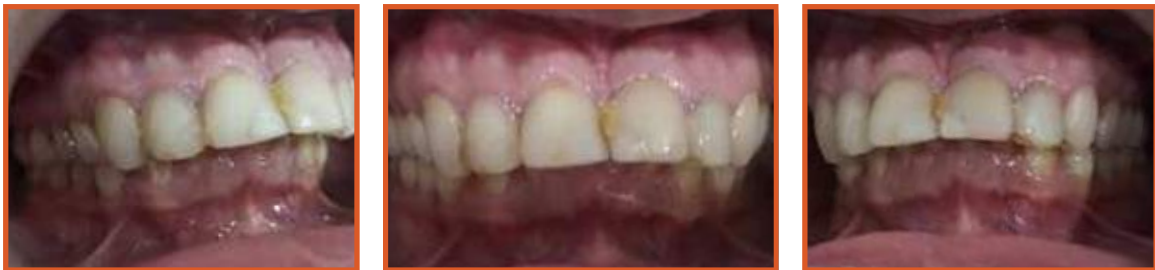

POST TREATMENT ORAL IMAGES



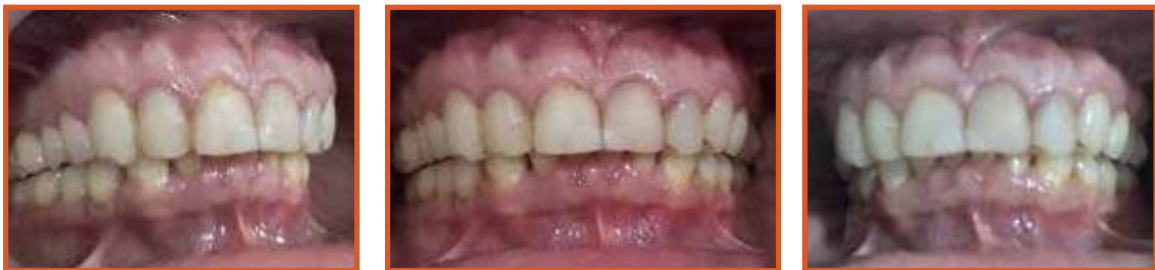

Treatment Plan: Anterior proclination corrected with IPR.

Case Type: (16 sets)

Attachments: Retentive attachments: 16, 12, 22,26, 36, 34 , 44, 46.

Duration of Treatment: 80 months.

Critical Appraisal: Results achieved in time Bite settling required.

Retention Protocol: Frenectomy and Upper and lower fixed retention & Removable essix retainer at night time wear for 1 year

Chief Complaint: Spacing.

Diagnosis: Angles class 1 malocclusion with anterior Spacing.

PRETREATMENT ORAL IMAGES



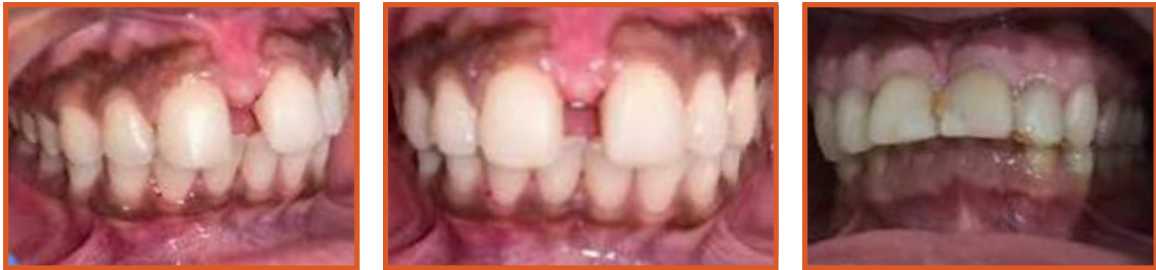

POST TREATMENT ORAL IMAGES



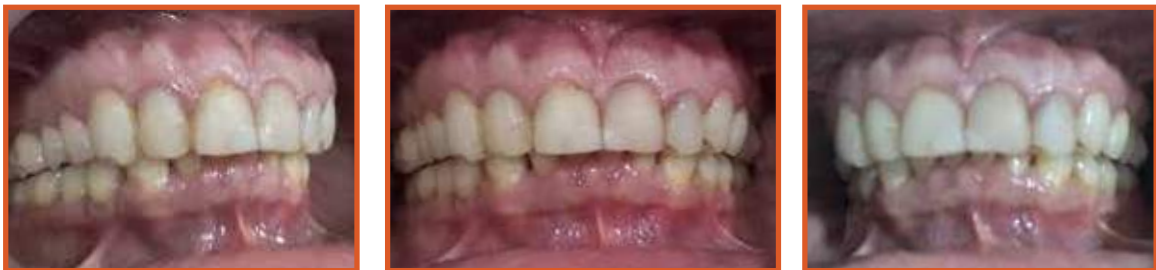

Treatment Plan: Spaces closed with IPR.

Case Type: (24 sets)

Attachments: Retentive attachments: 16, 14, 12, 22, 24, 26, 36, 34, 32, 42, 44, 46

Duration of Treatment: 12 months.

Critical Appraisal: Results achieved in time Bite settling required.

Retention Protocol: Frenectomy and Upper and lower fixed retention and Removable essix retainer at night time wear for 1 year.

NOW CONNECT WITH THE MY DENT TEAM



www.mydentaligners.com

 9849492909

 www.mydentaligners.com

 support@mydentaligners.com