

where ever  
you go....  
take a smile  
with you



# CASE COMPENDIUM

Contact with us:

9849492909

[support@mydentaligner.com](mailto:support@mydentaligner.com)

**Chief Complaint:** Space closure.

**Diagnosis:** Angles class 1 malocclusion with anterior Spacing.

---

## PRETREATMENT ORAL IMAGES



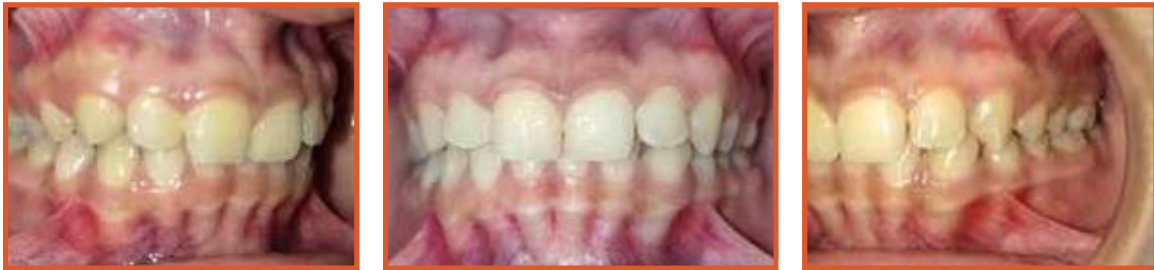

## POST TREATMENT ORAL IMAGES



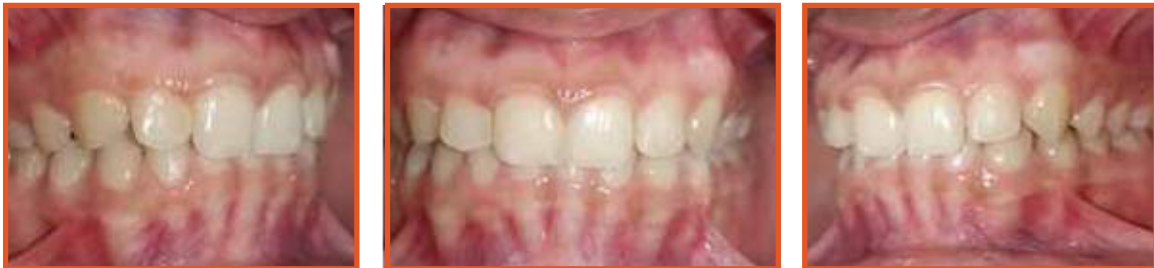

---

**Treatment Plan:** Spaces closed.

**Case Type:** (23 sets)

**Attachments:** Retentive attachments - 16, 14, 12, 22, 24, 26, 36, 32, 42, 46

**Duration of Treatment:** 11.5 months

**Critical Appraisal:** Results achieved in time, Bite settling required.

**Retention Protocol:** Frenectomy, upper and lower fixed retention & removable essix retainer at night time wear for 1 year.

**Chief Complaint:** Space closure, Deepbite correction and proclination correction  
**Diagnosis:** Angles class 1 malocclusion with anterior Spaces.

---

## PRETREATMENT ORAL IMAGES



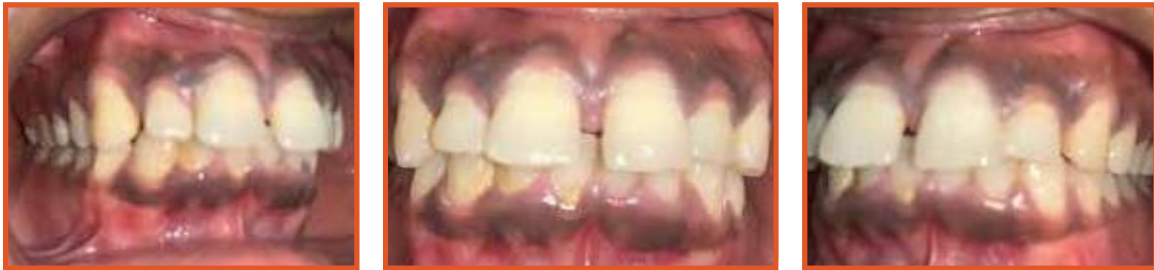

## POST TREATMENT ORAL IMAGES



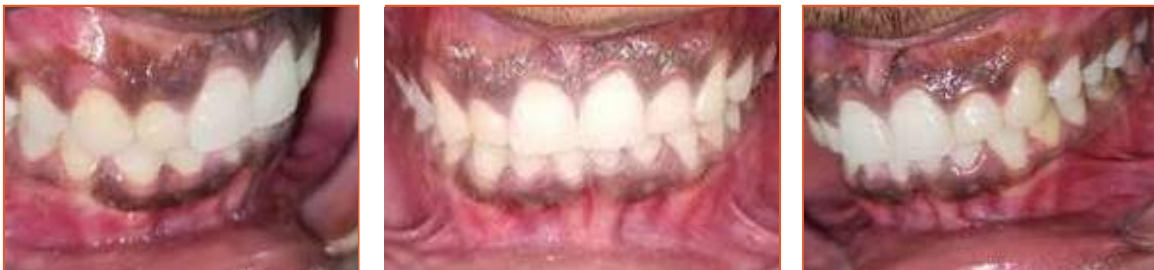

---

**Treatment Plan:** Spaces closed, Maximum Proclination and Deepbite correction possible with Aligners have been completed.

**Case Type:** (32 sets)

**Attachments:** Retentive attachments - 16, 12, 22, 26, 36, 34, 44, 46

**Duration of Treatment:** 16 months

**Critical Appraisal:** Results achieved in time, Bite settling required.

**Retention Protocol:** Frenectomy, Upper and lower fixed retention & removable essix retainer at night time wear for 1 year

**Chief Complaint:** Upper Space closure.

**Diagnosis:** Angles class 1 malocclusion with Space.

---

## PRETREATMENT ORAL IMAGES



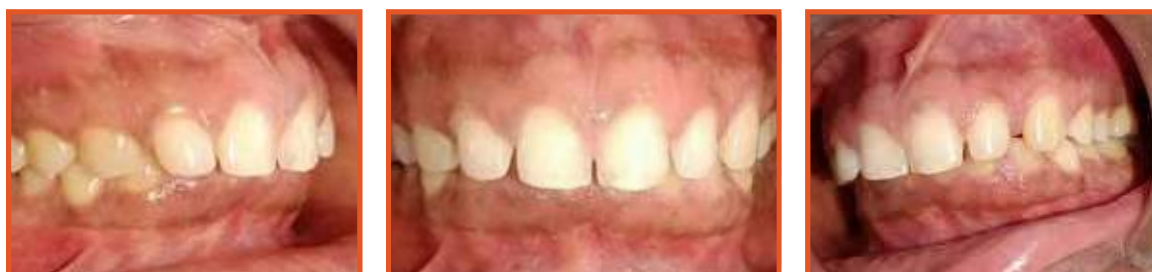

## POST TREATMENT ORAL IMAGES



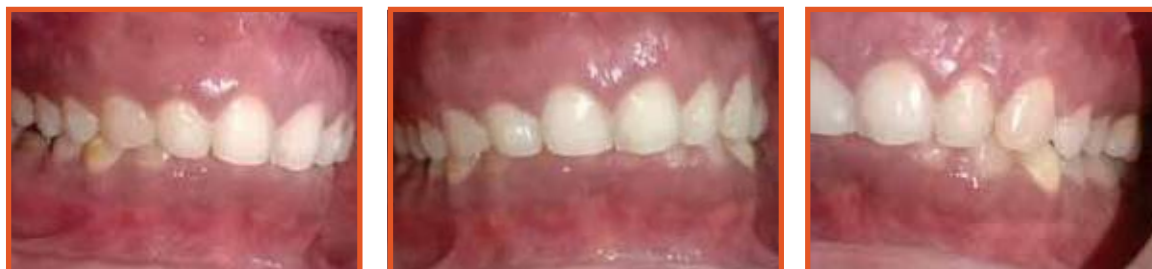

---

**Treatment Plan:** Spaces closed.

**Case Type:** (32 sets)

**Attachments:** Retentive attachments - 16, 14, 12, 22, 24, 26, 36, 34, 44, 46

Mesiodistal movements - 32, 31, 41, 42

**Duration of Treatment:** 8 months

**Critical Appraisal:** Results achieved in time, Bite settling required.

**Retention Protocol:** Frenectomy, Upper and lower fixed retention & removable essix retainer at night time wear for 1 year.

**Chief Complaint:** Crowding correction

**Diagnosis:** Angles class 1 malocclusion with anterior Crowding.

---

## PRETREATMENT ORAL IMAGES



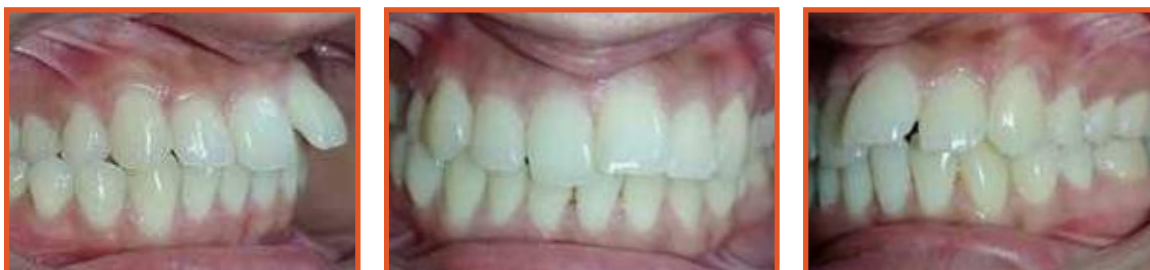

## POST TREATMENT ORAL IMAGES



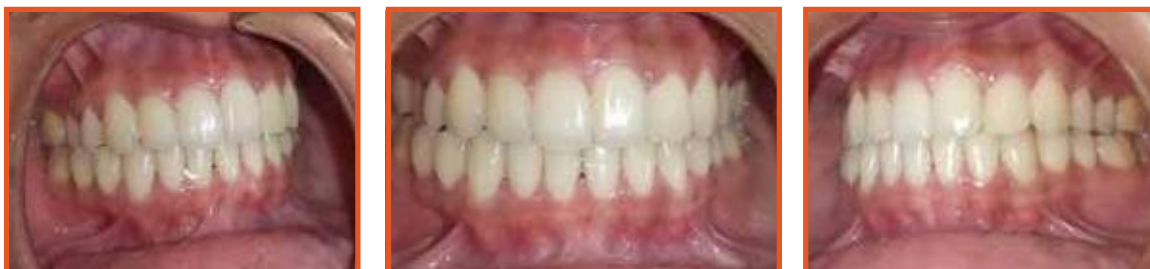

---

**Treatment Plan:** Crowding corrected with IPR.

**Case Type:** (18 sets)

**Attachments:** Retentive attachments - 16, 12, 22, 26, 36, 34, 44, 46

**Duration of Treatment:** 9 months

**Critical Appraisal:** Results achieved in time, Bite settling required.

**Retention Protocol:** Frenectomy, Upper and lower fixed retention & removable essix retainer at night time wear for 1 year.

# NOW CONNECT WITH THE MY DENT TEAM



[www.mydentaligners.com](http://www.mydentaligners.com)

 9849492909

 [www.mydentaligners.com](http://www.mydentaligners.com)

 [support@mydentaligners.com](mailto:support@mydentaligners.com)