

where ever
you go....
take a smile
with you



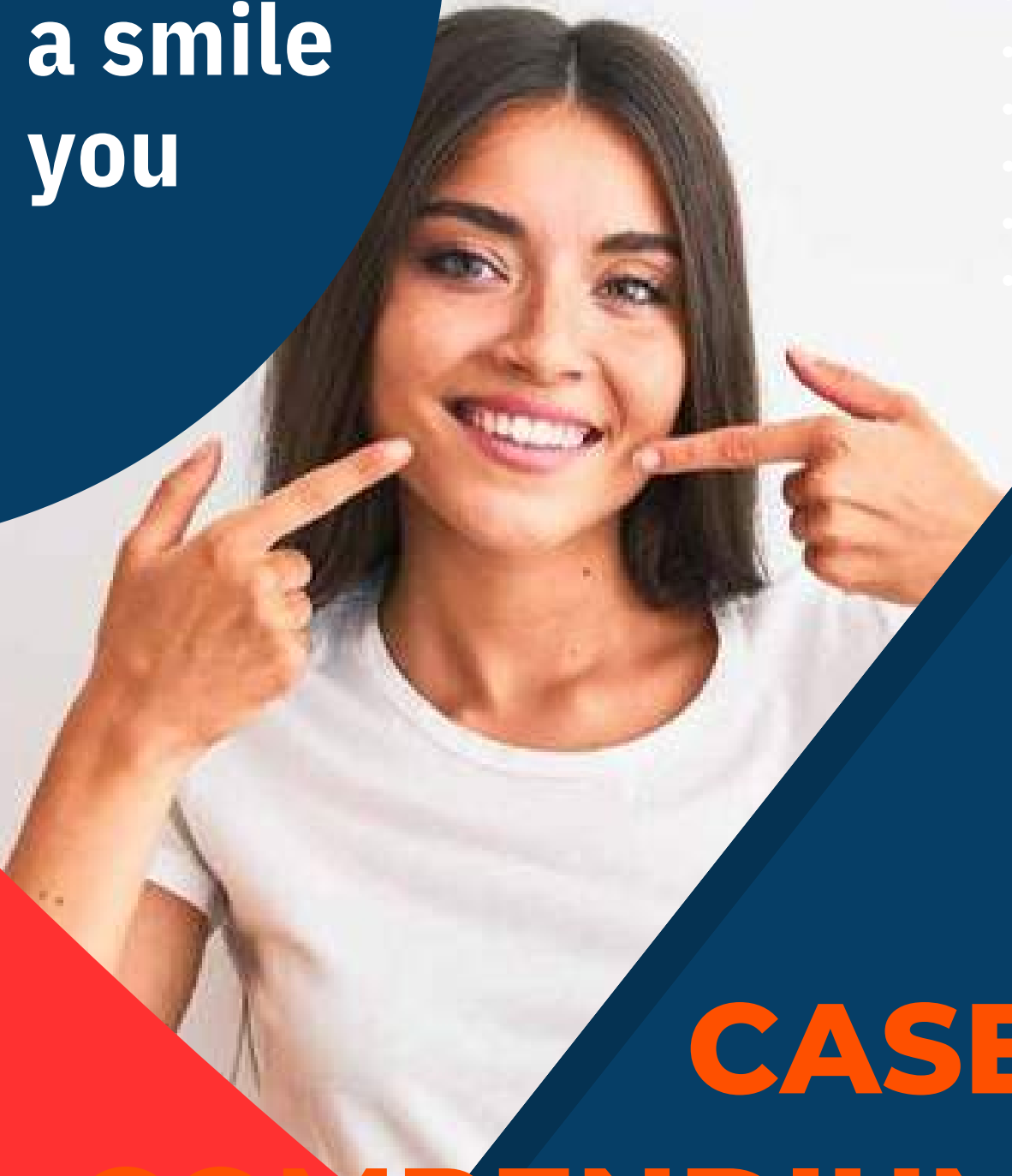

CASE COMPENDIUM

Contact with us: 9849492909
support@mydentaligners.com

Chief Complaint: Spaces in upper front teeth and misaligned lower teeth.

Diagnosis: Angles class 1 malocclusion with spacing in upper anteriors and crowding in lower anteriors.

PRETREATMENT ORAL IMAGES



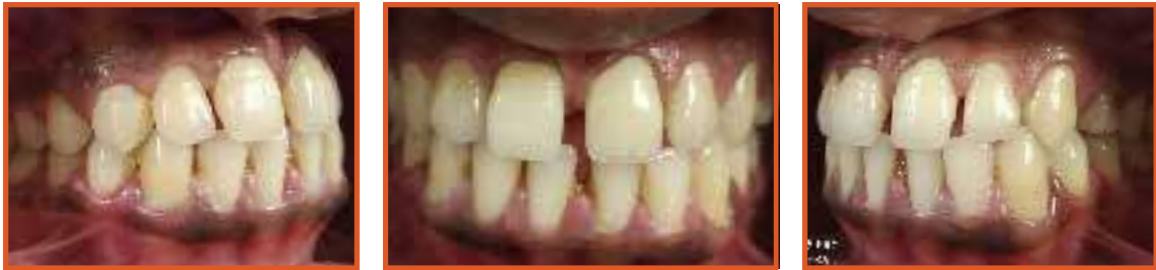

POST TREATMENT ORAL IMAGES



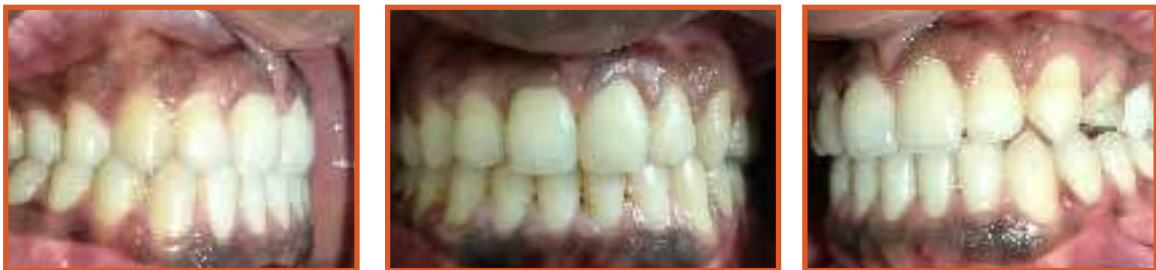

Treatment Plan: Controlled tipping of upper anteriors for space closure
Alignment of lower arch done using IPR.

Case Type: Intermediate (28 sets)

Attachments: Retentive attachments - 16, 23, 26, 36, 33, 43, 46.

Root Control Attachments – 11, 21. Extrusion attachments - 12, 22.

Duration of Treatment: 14 months

Critical Appraisal: Good finish achieved in stipulated time frame.

Retention Protocol: Upper and lower lingual bonded retainer.

Removable essix retainer at night time wear for 1 year.

Chief Complaint: Space closure

Diagnosis: Angles class 1 malocclusion with anterior Spacing.

PRETREATMENT ORAL IMAGES



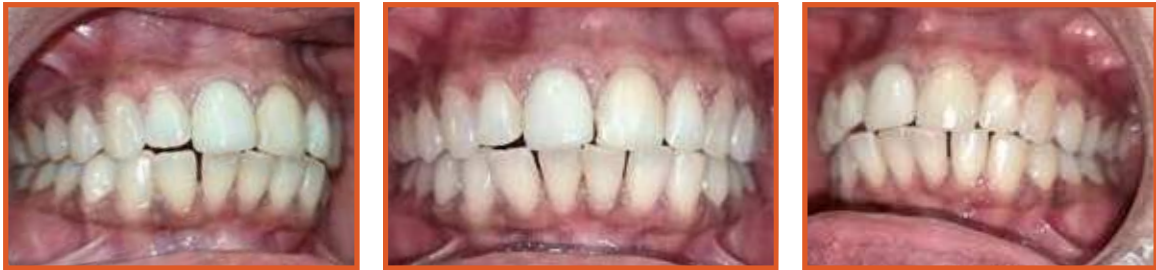

POST TREATMENT ORAL IMAGES



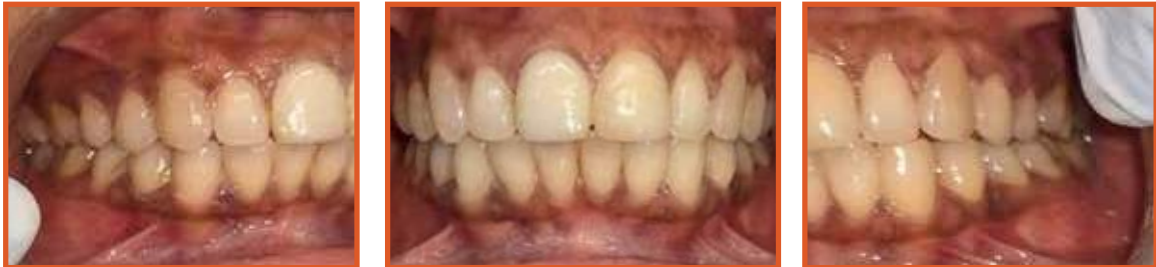

Treatment Plan: Spaces closed and proclination corrected with IPR.

Case Type: (14 sets)

Attachments: Retentive attachments: 16, 26, 36, 32,43, 46.

Duration of Treatment: 7 months

Critical Appraisal: Results achieved in time Bite settling required.

Retention Protocol: Frenectomy and Upper and lower fixed retention and Removable essix retainer at night time wear for 1 year.

Chief Complaint: Space closure

Diagnosis: Angles class I malocclusion with anterior spacing.

PRETREATMENT ORAL IMAGES



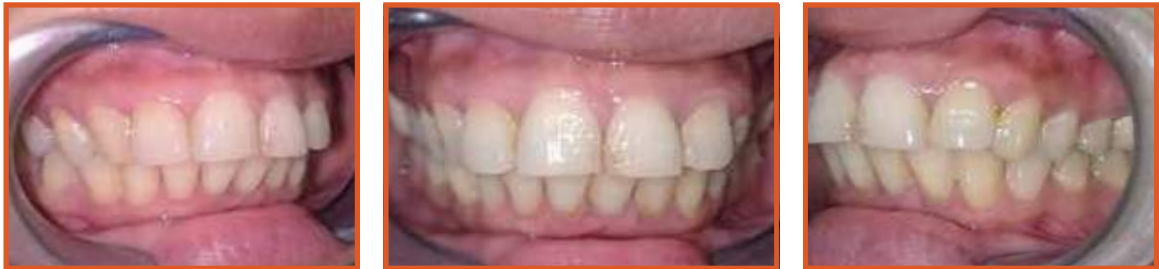

POST TREATMENT ORAL IMAGES



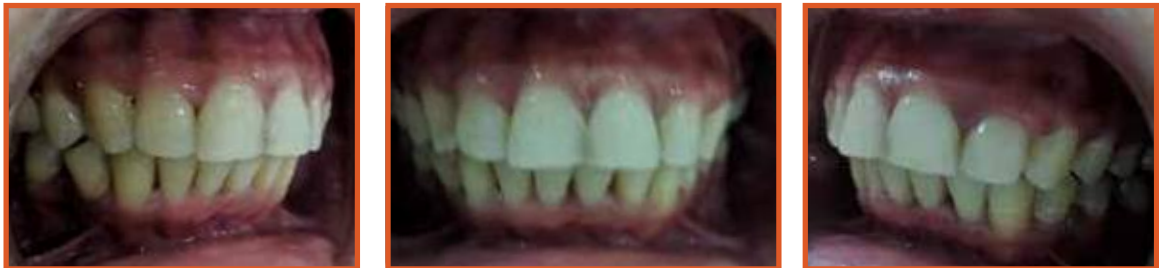

Treatment Plan: Spaces closed.

Case Type: (13 sets)

Attachments: Retentive attachments: 16, 14, 12, 22, 24, 26, 36, 34, 32, 42, 44, 47.

Duration of Treatment: 6.5 months

Critical Appraisal: Results achieved in time Bite settling required.

Retention Protocol: Frenectomy and Upper and lower fixed retention and Removable essix retainer at night time wear for 1 year.

Chief Complaint: Crowding

Diagnosis: Angles class 1 malocclusion with anterior Spacing.

PRETREATMENT ORAL IMAGES



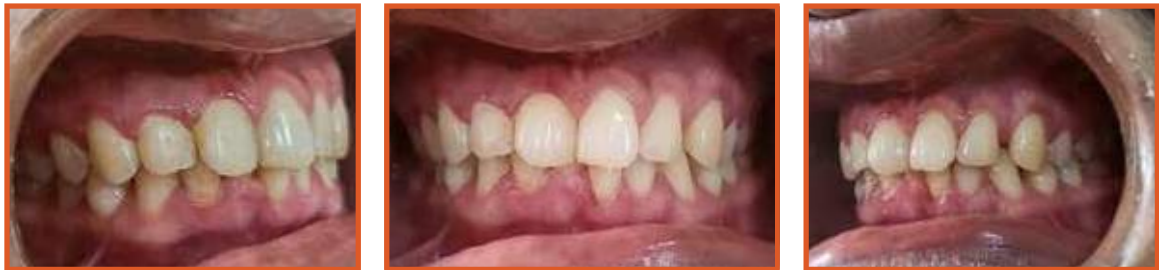

POST TREATMENT ORAL IMAGES



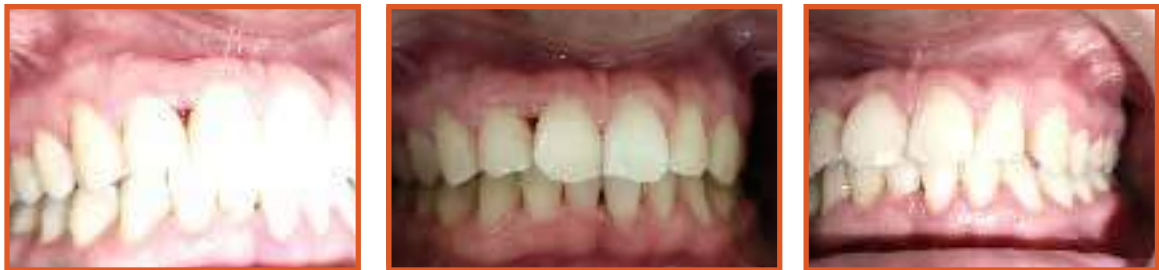

Treatment Plan: Crowding corrected.

Case Type: (13 sets)

Attachments: Retentive attachments: 16, 14, 12, 22, 24, 26, 36, 34, 32, 42, 44, 47.

Duration of Treatment: 6.5 months

Critical Appraisal: Results achieved in time Bite settling required

Retention Protocol: Frenectomy and Upper and lower fixed retention and Removable essix retainer at night time wear for 1 year.

NOW CONNECT WITH THE MY DENT TEAM



www.mydentaligners.com

 9849492909

 www.mydentaligners.com

 suppoert@mydentaligners.com