

where ever  
you go....  
take a smile  
with you



**CASE  
COMPENDIUM**

Contact with us:

9849492909

[support@mydentalaligners.com](mailto:support@mydentalaligners.com)



**Chief Complaint:** Alignment of upper and lower teeth.

**Diagnosis:** Angles class 1 malocclusion with anterior Crowding.

---

## PRETREATMENT ORAL IMAGES



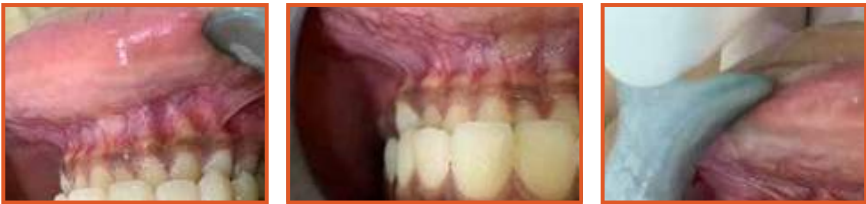

## POST TREATMENT ORAL IMAGES



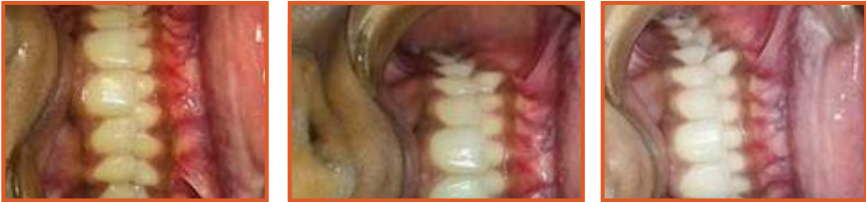

---

**Treatment Plan:** Crowding corrected.

**Case Type:** (21 sets)

**Attachments:** Retentive attachments: 16, 12, 22, 26, 36, 33,43,46

**Duration of Treatment:** 10.5 months

**Critical Appraisal:** Results achieved in time Bite settling required.

**Retention Protocol:** Upper and lower fixed retention and Removable essix retainer at night time wear for 1 year.

**Chief Complaint:** Space closure and proclination correction.

**Diagnosis:** Angles class 2 Div 1 malocclusion with anterior spacing & proclination. Angles class 2 Div 1 malocclusion with anterior spacing and proclination.

---

## PRETREATMENT ORAL IMAGES



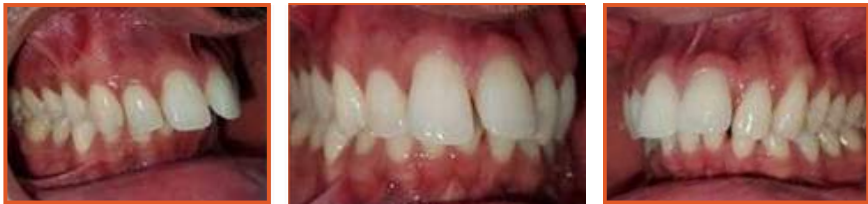

## POST TREATMENT ORAL IMAGES



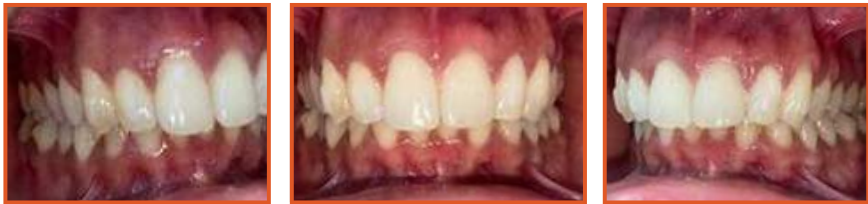

---

**Treatment Plan:** Spaces closed and maximum proclination correction possible with Aligners have been completed.

**Case Type:** (15 sets)

**Attachments:** Retentive attachments: 16, 13, 12, 22, 23, 26, 36, 33, 43, 46

**Duration of Treatment:** 7.5 months

**Critical Appraisal:** Results achieved in time Bite settling required.

**Retention Protocol:** Frenectomy and Upper and lower fixed retention and removable essix retainer at night time wear for 1 year.

**Chief Complaint:** Space closure and proclination correction.

**Diagnosis:** Angles class 1 malocclusion with anterior spacing and proclination.

---

## PRETREATMENT ORAL IMAGES



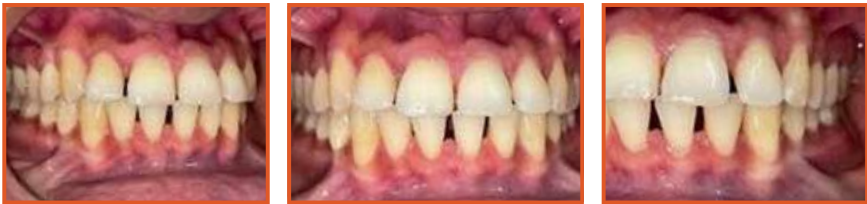

## POST TREATMENT ORAL IMAGES



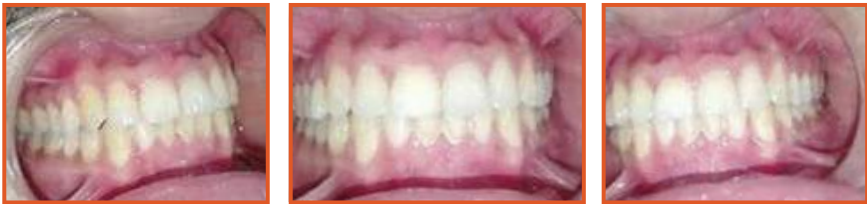

---

**Treatment Plan:** Spaces closed and maximum proclination correction possible with Aligners have been completed.

**Case Type:** (26 sets)

**Attachments:** Retentive attachments: 16, 26, 36, 34, 44, 46

**Duration of Treatment:** 13 months

**Critical Appraisal:** Results achieved in time Bite settling required.

**Retention Protocol:** Frenectomy and Upper and lower fixed retention and removable essix retainer at night time wear for 1 year.

**Chief Complaint:** Space closure and proclination correction.

**Diagnosis:** Angles class 1 malocclusion with anterior spacing and proclination.

---

## PRETREATMENT ORAL IMAGES



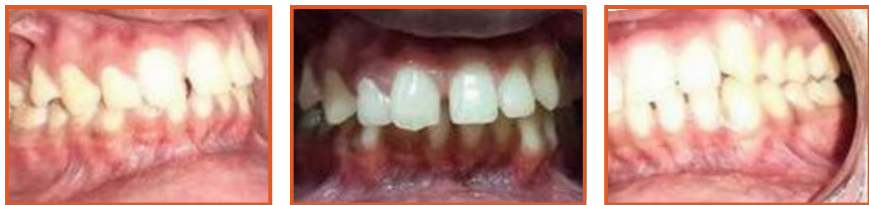

## POST TREATMENT ORAL IMAGES



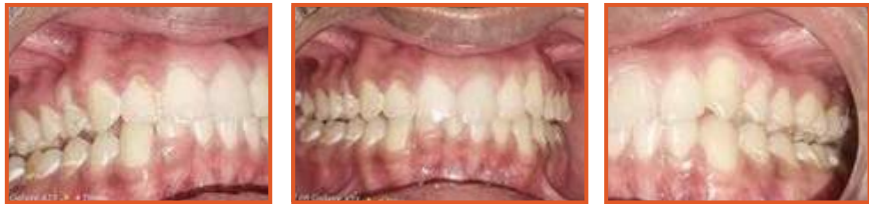

---

**Treatment Plan:** Spaces closed and maximum proclination correction possible with Aligners have been completed.

**Case Type:** (34 sets)

**Attachments:** Retentive attachments: 16, 14,24,26, 36, 34, 44, 46

**Duration of Treatment:** 17.5 months

**Critical Appraisal:** Results achieved in time Bite settling required.

**Retention Protocol:** Frenectomy and Upper and lower fixed retention & Removable essix retainer at night time wear for 1 year.

# NOW CONNECT WITH THE MY DENT TEAM



[www.mydentaligners.com](http://www.mydentaligners.com)

 9849492909

 [www.mydentaligners.com](http://www.mydentaligners.com)

 [support@mydentaligners.com](mailto:support@mydentaligners.com)