

where ever  
you go....  
take a smile  
with you



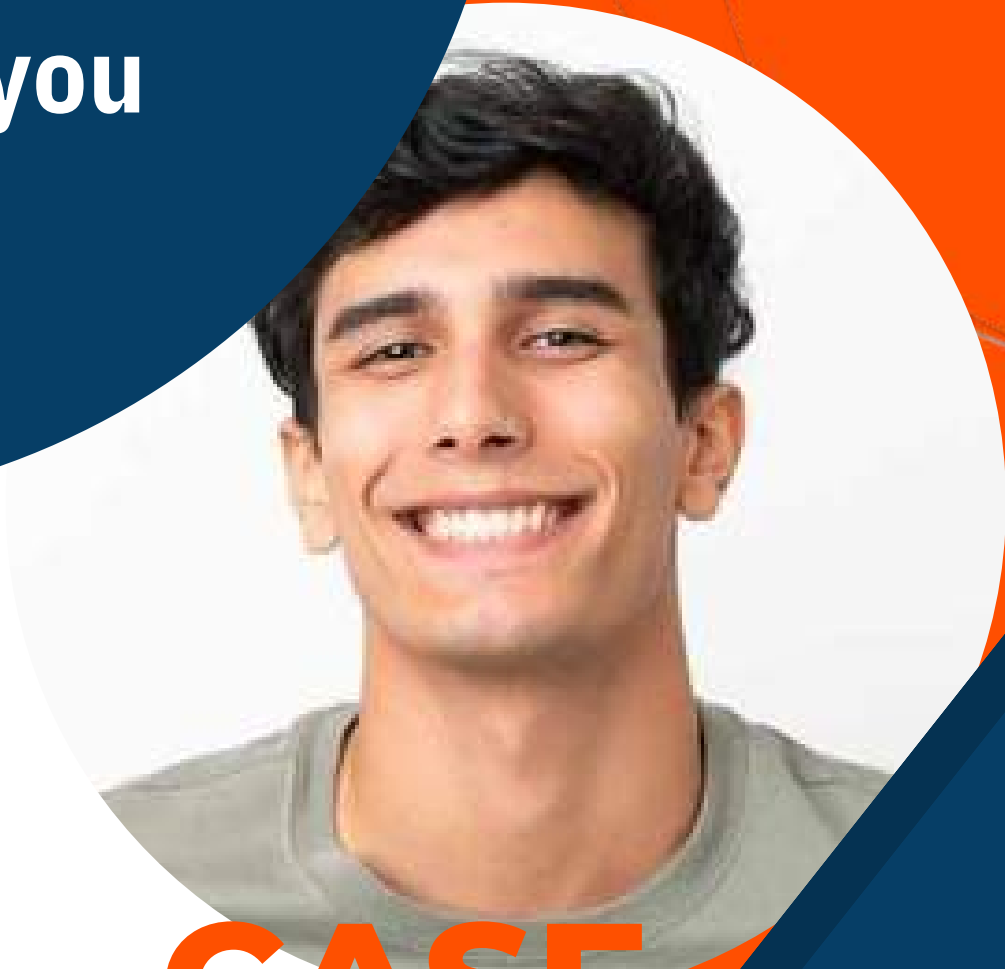

**CASE**

**COMPENDIUM**

Contact with us: 9849492909  
support@mydentalaligners.com

**Chief Complaint:** Space closure

**Diagnosis:** Angles class 1 malocclusion with anterior spacing.

---

## PRETREATMENT ORAL IMAGES



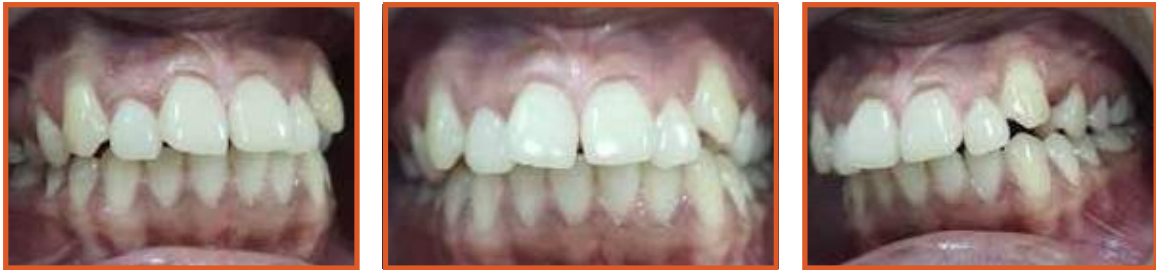

## POST TREATMENT ORAL IMAGES



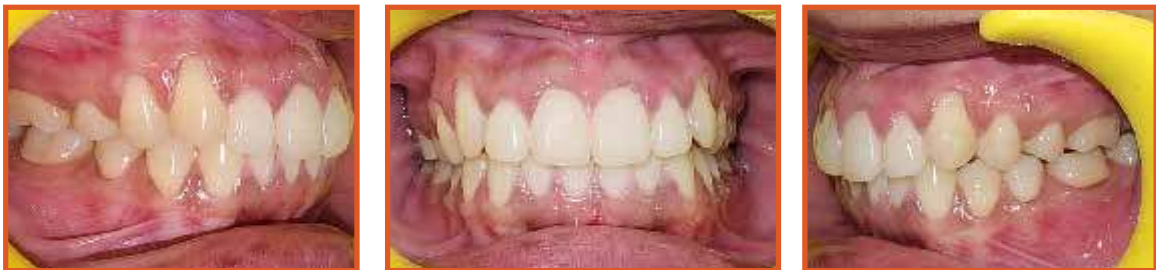

---

**Treatment Plan:** Deciduous extraction Spaces closed.

**Case Type:** (42 sets)

**Attachments:** Retentive attachments: 16, 14, 12, 22, 24, 26, 36, 34, 32, 42, 44, 46

**Duration of Treatment:** 21 months

**Critical Appraisal:** Results achieved in time Bite settling required.

**Retention Protocol:** Frenectomy and Upper and lower fixed retention and Removable essix retainer at night time wear for 1 year.

**Chief Complaint:** Space closure.

**Diagnosis:** Angles class 1 malocclusion with anterior spacing.

---

## PRETREATMENT ORAL IMAGES



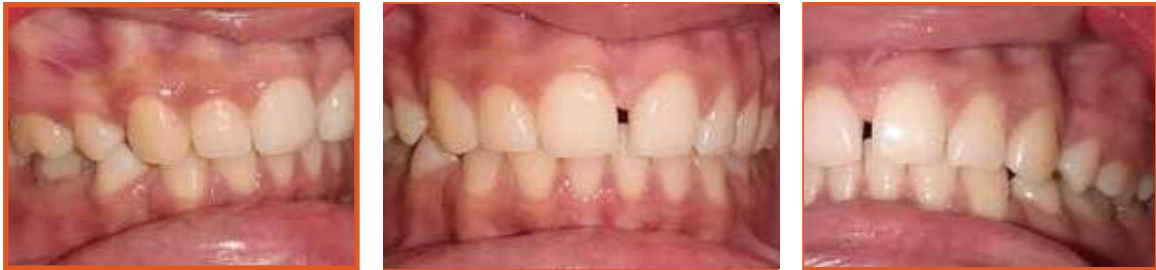

## POST TREATMENT ORAL IMAGES



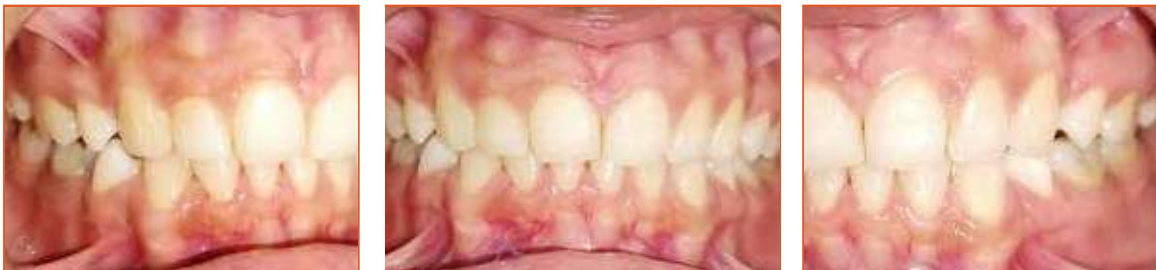

---

**Treatment Plan:** Spaces closed with IPR.

**Case Type:** (27 sets)

**Attachments:** Retentive attachments: 16, 26, 36, 32,43, 46.

**Duration of Treatment:** 13.5 months

**Critical Appraisal:** Results achieved in time Bite settling required.

**Retention Protocol:** Frenectomy and Upper and lower fixed retention and Removable essix retainer at night time wear for 1 year.

**Chief Complaint:** Space closure.

**Diagnosis:** Angles class 1 malocclusion with anterior spacing.

---

## PRETREATMENT ORAL IMAGES



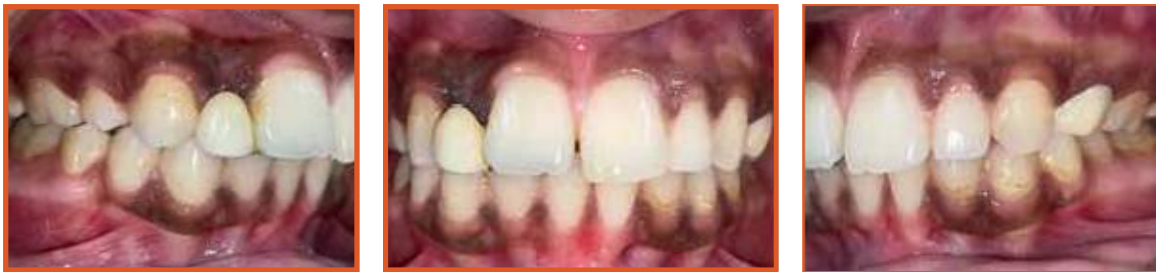

## POST TREATMENT ORAL IMAGES



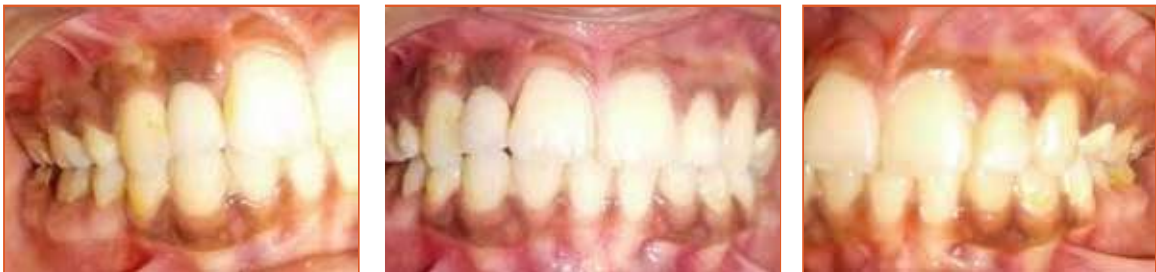

---

**Treatment Plan:** Spaces closed.

**Case Type:** (18 sets)

**Attachments:** Retentive attachments: 16, 14, 12, 22, 24, 26, 36, 34,32,42, 44, 47.

**Duration of Treatment:** 9 months

**Critical Appraisal:** Results achieved in time Bite settling required.

**Retention Protocol:** Frenectomy and Upper and lower fixed retention and Removable essix retainer at night time wear for 1 year.

**Chief Complaint:** Crowding.

**Diagnosis:** Angles class 1 malocclusion with anterior crowding.

---

## PRETREATMENT ORAL IMAGES



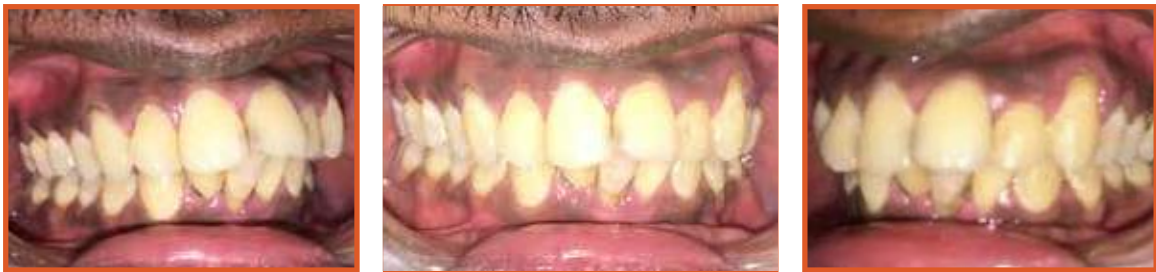

## POST TREATMENT ORAL IMAGES



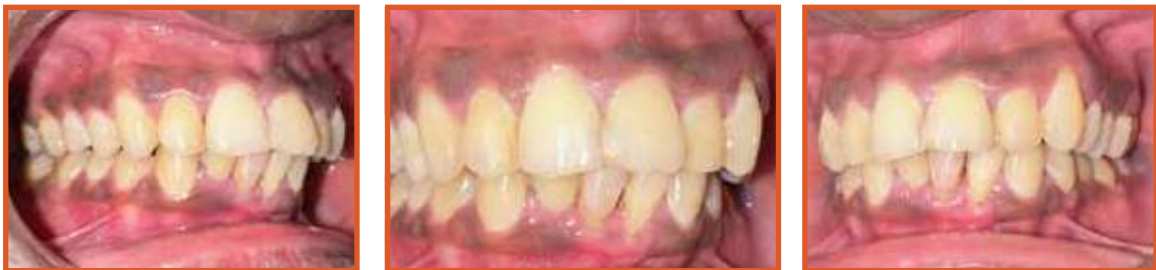

---

**Treatment Plan:** Crowding corrected.

**Case Type:** (19 sets)

**Attachments:** Retentive attachments: 16, 14, 12, 22, 24, 26, 36, 34,32,42, 44, 46

**Duration of Treatment:** 8 months

**Critical Appraisal:** Results achieved in time Bite settling required.

**Retention Protocol:** Frenectomy and Upper and lower fixed retention and Removable essix retainer at night time wear for 1 year.

# NOW CONNECT WITH THE MY DENT TEAM



[www.mydentaligners.com](http://www.mydentaligners.com)

 9849492909

 [www.mydentaligners.com](http://www.mydentaligners.com)

 [support@mydentaligners.com](mailto:support@mydentaligners.com)